Preoperative computed tomography-guided localization for pulmonary nodules: comparison between hook-wire and anchored needle localization

Wen-Jie Zhou¹, Gang Chen², Ya-Yong Huang², Peng Peng³, Peng-Hua Lv¹, Jing-Li Lv⁴

¹Department of Interventional Radiology, Northern Jiangsu People's Hospital, Clinical Medical College of Yangzhou University, Yangzhou, China

Videosurgery Miniinv 2024; 19 (1): 91–99 DOI: https://doi.org/10.5114/wiitm.2023.134158

Abstract

Introduction: Both hook-wire (HW) and anchored needle (AN) techniques can be used for preoperative computed tomography (CT)-guided localization for pulmonary nodules (PNs). But the outcomes associated with these two materials remain unclear.

Aim: To assess the relative safety and efficacy of preoperative CT-guided HW and AN localization for PNs.

Material and methods: This was a retrospective analysis of data collected from two institutions. Consecutive patients with PNs between January 2020 and December 2021 who underwent preoperative CT-guided HW or AN localization followed by video-assisted thoracoscopic surgery (VATS) procedures were included in these analyses, which compared the safety and clinical efficiency of these two localization strategies.

Results: In total, 98 patients (105 PNs) and 93 patients (107 PNs) underwent CT-guided HW and AN localization procedures, respectively. The HW and AN groups exhibited similar rates of successful PN localization (95.2% vs. 99.1%, p = 0.117), but the dislodgement rate in the HW group was significantly higher than that for the AN group (4.8% vs. 0.0%, p = 0.029). The mean pain score of patients in the HW group was significantly higher than that for the AN group (p = 0.001). HW and AN localization strategies were associated with comparable pneumothorax (21.4% vs. 16.1%, p = 0.349) and pulmonary hemorrhage (29.6% vs. 23.7%, p = 0.354) rates. All patients other than 1 individual in the HW group successfully underwent VATS-quided limited resection.

Conclusions: These data suggest that AN represents a safe, well-tolerated, feasible preoperative localization strategy for PNs that may offer value as a replacement for HW localization.

Key words: localization, pulmonary nodule, hook-wire, anchored needle.

Introduction

In the early stages of development, lung cancer first manifests in the form of pulmonary nodules (PNs) [1–3]. The advent of extensive low-dose computed tomography (CT)-based screening strategies

has led to a marked increase in the rate of stage I lung cancer development and a corresponding drop in cancer-associated mortality [4]. In subjects exhibiting PNs \leq 8 mm in diameter, regular CT-based follow-up is recommended [5], whereas biopsy is rec-

Address for correspondence

Jing-Li Lv, Department of Sterilization and Supporting, Xuzhou Central Hospital, Xuzhou, China, e-mail: ljl100331@163.com

²Department of Radiology, Xuzhou Central Hospital, Xuzhou, China

³Department of Radiology, The Affiliated Jiangning Hospital of Nanjing Medical University, Nanjing, China

⁴Department of Sterilization and Supporting, Xuzhou Central Hospital, Xuzhou, China

ommended for all PNs larger than this size [5]. The diagnosis of PNs, however, is ultimately based on pathological diagnosis following surgical resection.

Video-assisted thoracoscopic surgery (VATS)-assisted wedge or segmental resection procedures have been widely utilized to diagnose PNs, as they allow for more limited resection such that the entirety of the PN can be removed while minimizing damage to the lungs [6-8]. These limited resection procedures can also achieve curative efficacy for lung tumors that have yet to become invasive [9]. Certain types of PNs including smaller nodules, deeper nodules, and ground glass nodules (GGNs), however, tend to be difficult to visualize or palpate during VATS procedures. In these cases, preoperative PN localization is required as a means of increasing the success rate of VATS-based limited resection procedures, minimizing the need for conversion to thoracotomy [10].

As it is quick, simple, and associated with a high success rate, CT-guided hook-wire (HW) localization is the most common strategy used in this context [11]. The HW approach, however, was developed for breast nodule localization [12], and its use for PN localization thus entails certain drawbacks. The rigid construction of the HW often subjects patients to discomfort. In addition, the HW can become dislodged when patients move or change position as it only includes a single hook at the distal end [11], with a 6% dislodgement rate having been reported in one recent meta-analysis [11]. In an effort to address these issues, anchored needle (AN) localization was developed as an alternative approach to identifying the locations of PNs [13]. Relative to HW localization, the AN approach entails a device with an anchor-like shape that consists of 4 claws rather than a hook, allowing for greater stability. AN approaches also utilize smooth sutures rather than steel wire when connecting the anchor, potentially improving post-localization comfort for patients [9]. However, there has been a lack of research assessing the relative clinical efficacy of HW- and AN-based PN localization.

Aim

The present study was thus designed to compare the safety and efficacy of preoperative CT-guided HW and AN localization strategies for patients with PNs.

Material and methods

This retrospective analysis was approved by both participating institutions, which waived the requirement for informed consent.

Patients

Between January 2020 and December 2021, consecutive patients with PNs who underwent preoperative CT-guided localization via a HW- or AN-based approach with subsequent VATS resection were included in this study. To be eligible for study inclusion, patients needed to exhibit: (a) PNs \leq 30 mm in size; (b) PNs lacking a corresponding definite pathological diagnosis; and (c) PNs considered to exhibit a high risk of malignancy based on the Lung-RADS assessment [1]. Patients were excluded if: (1) the distance between the PN and the pleura was > 4 mm; (b) PNs were < 6 mm in size; (c) they exhibited typical metastatic PNs; or (d) they exhibited severe comorbidities.

CT-guided localization

Two radiologists with over 5 years of CT-guided interventional experience performed all procedures with a 16-row CT instrument (Siemens, Berlin, Germany) and the following settings: 120 kV, 150 mA, and 1 mm thickness. Patients were positioned as appropriate based on target PN locations, and the needle pathway was selected based on the shortest path between the skin and the target PN that avoided the ribs, lung bullae, and large blood vessels. Local anesthesia was used during all localization procedures.

HW localization was performed with a HW and a 21-gauge, 10-cm-long cannula (Argon Medical Devices, Inc, Athens, TX). Based on the chosen needle pathway, an introducer needle was inserted into the lung parenchyma, and repeated CT scanning was performed to confirm that the positioning and direction of the needle tip were correct. The needle tip was then maneuvered until it was within 1 cm of the target nodule, and the HW was released after confirming the needle tip position (Photos 1 A–C).

AN localization was performed with an AN using a 20-gauge and 10- or 15-cm long cannula (Senscure, Ningbo, China). Needle punctures were performed in a manner identical to the approach used for HW localization. During AN placement, the removal of the

safety buckle and the pressing of the pusher were performed to release the anchor into the lung parenchyma surrounding the target nodule. The needle was then withdrawn while leaving the tri-colored suture connected with the anchor remaining in the needle track. As the tri-colored suture length exceeded the distance between the tip of the needle and the pleura along the puncture path, the distal suture end remained outside of the pleura (Photos 2 A–C).

For patients with multiple PNs in need of localization, a one-stage CT-guided localization procedure was performed for all target nodules. All patients were evaluated via an additional CT scan to detect any localization-related complications.

VATS procedures

VATS-guided wedge or segmental resection was routinely performed within 3 h after localization

under general anesthesia. During VATS procedures, surgeons were able to easily identify the localization markers and to palpate them with their fingers. Based on the distance between the target PN and the target localization marker on CT examination, surgeons were able to confirm the position of the target nodule. A cutting suture device was used to perform either wedge or segmental resection based upon the distance between the pleura and the target PN. Specifically, wedge resection was performed other than in cases with a margin of > 2 cm from the edge of the PN, in which case segmental resection was performed.

Resected PNs were sent to the Department of Pathology for rapid pathological examination. In cases where invasive lung cancer was diagnosed, additional lobectomy and lymphadenectomy were conducted. Further lobectomy was not performed in

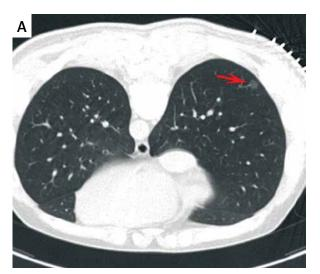

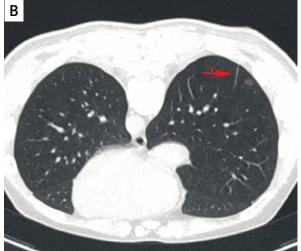

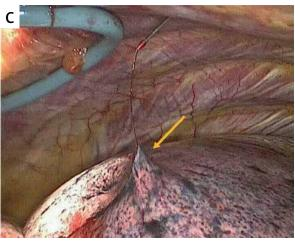

Photo 1. Procedures of CT-guided HW localization. **A** – CT image shows the GGN (arrow) at the right lower lobe. **B** – The HW (arrow) was placed near the GGN for localization. **C** – The HW (arrow) could be seen during the VATS procedures

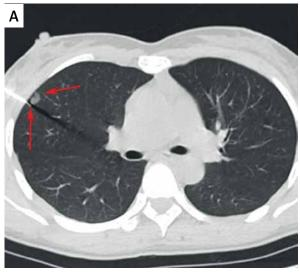

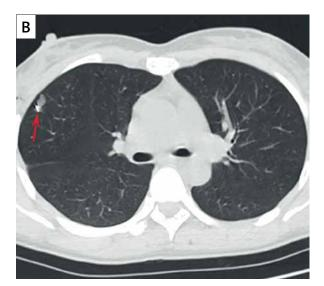

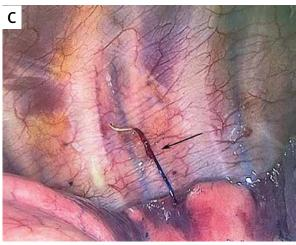

Photo 2. Procedures of CT-guided AN localization. A-CT image shows the needle tip (long arrow) placed near the GGN (short arrow). B-T he anchor claw (arrow) was placed just beside the PN for localization. C-T he tri-colored suture (arrow) could be seen during the VATS procedures

any other cases. In patients with mini-invasive lung cancer, lymph node sampling was performed.

Definitions and endpoints

Technical success for CT-guided localization procedures was defined by the ability to visualize the selected localization materials (HW or AN) during VATS resection procedures without their becoming dislodged and by the presence of the target PN within the resected lung parenchyma segment. The CT-guided localization duration was measured as the period between the initial and final CT scans. Pain severity associated with the localization procedure was measured with a visual analog scale (VAS, 0–10). VATS procedure duration was measured from first incision to wound closure.

The technical success rate of CT-guided localization procedures was the primary endpoint for this

study, while localization duration, VAS scores, incidence of localization-related complications, VATS duration, blood loss, surgical type, and final diagnoses were secondary outcomes.

Statistical analysis

SPSS 16.0 (SPSS, Inc., IL, USA) was used for all statistical analyses. Continuous data that were and were not normally distributed were respectively reported as means \pm standard deviations and medians (Q1; Q3), and were compared using Student's t-test or the Mann-Whitney U test. The χ^2 test or Fisher's exact test was used when analyzing categorical data. Risk factors related to the incidence of pneumothorax and pulmonary hemorrhage were identified through a logistic regression approach, with those variables exhibiting a p-value < 0.1 in univariate analyses having

been included in the multivariate analysis. P < 0.05 was selected as the threshold to define significance.

Results

Patient characteristics

In total, 98 patients (105 PNs) and 93 patients (107 PNs) underwent CT-guided HW and AN localization procedures, respectively (Table I). The HW and AN groups included 91 and 82 patients, respectively, who underwent localization of a single PN, and 7 and 11 patients, respectively, who underwent localization of multiple PNs.

Localization outcomes

The rates of successful localization in the HW and AN groups were 95.2% (100/105) and 99.1% (106/107), respectively (p = 0.117, Table II). Technical failure impacted 5 patients (5 PNs) in the HW group as a consequence of HW dislodgement, and

1 patient (2 PNs) in the AN group owing to pneumothorax following the successful localization of the first PN, after which the needle tip was unable to penetrate the pulmonary parenchyma, leading to localization failure. A significantly higher dislodgement rate was thus observed in the HW group (4.8% vs. 0.0%, p = 0.029). Both groups exhibited similar localization duration (p = 0.745), but the mean VAS score for the HW group was significantly lower than that for the AN group (p = 0.001).

Localization-related complications

Pneumothorax impacted 21 (21.4%) and 15 (16.1%) patients following HW and AN localization, respectively (p = 0.349). Univariate analyses indicated that the localization of multiple PNs (p = 0.028) and changing location (p = 0.01) were significantly associated with pneumothorax incidence, although neither remained significant upon subsequent multivariate analysis (p = 0.672 and 0.158).

Table I. Comparison of baseline characteristics between groups

Parameter	Hook-wire group	Anchored needle group	<i>P</i> -value
Patients number	98	93	_
Age [years]	56.9 ±9.8	55.8 ±11.6	0.478
Gender:			0.507
Male	35	29	
Female	63	64	
Smoking history	24	18	0.392
Malignant history	14	21	0.139
Nodule number	105	107	0.268
Single	91	82	
Multiple	7	11	
Diameter [mm]	8.7 ±2.5	8.5 ±2.1	0.675
Nodule-pleura distance [mm]	10.0 (Q1: 4.2; Q3: 20.0)	10.0 (Q1: 5.0; Q3: 20.0)	0.238
Nature of the nodules:			0.317
Solid	25	32	
GGN	80	75	
Sides of the lung:			0.053
Left	49	36	
Right	56	71	
Lobes:			0.445
Upper	71	67	
Non-upper	34	40	

GGN – ground glass nodule.

Table II. Comparison of localization-related data

Parameter	Hook-wire group	Anchored needle group	<i>P</i> -value
Successful localization rate	95.2% (100/105)	99.1% (106/107)	0.117
Dislodgement	5 (4.8%)	0 (0%)	
Duration of localization [min]	8.5 (Q1: 7.0; Q3: 11.3)	9.0 (Q1: 7.0; Q3: 11.5) 0.745	
VAS	4.5 ±0.6	3.1 ±0.4	0.001
Complications:			
Pneumothorax	21.4% (21/98)	16.1% (15/93)	0.349
Pulmonary hemorrhage	29.6% (29/98)	23.7% (22/93)	0.354

VAS – visual analog scale.

Pulmonary hemorrhage affected 29 (29.6%) and 23 (23.7%) patients who underwent HW and AN localization, respectively (p = 0.354), and univariate analyses failed to identify any risk factors associated with this complication.

VATS outcomes

With the exception of 1 patient who underwent HW localization, all VATS-guided limited resection procedures were successful (Table II). While technical failure impacted the localization outcomes for 5 patients in the HW group, 4 were ultimately able to undergo limited resection successfully as the point of bleeding caused by the puncture needle was still visible in the visceral pleura during the VATS procedure. For this same reason, the 1 patient in the AN

group who experienced technical failure was also able to undergo limited resection. There were no instances of conversion to thoracotomy. Surgery types are presented in Table II. The median VATS duration (60 min vs. 80 min, p = 0.002) and blood loss levels (10 ml vs. 20 ml, p = 0.001) in the HW group were significantly lower than those for the AN group. The final diagnoses are presented in Table III.

Multiple PN localization

Subgroup analyses based on the localization of multiple PNs are presented in Table III. In total, HW localization was performed for 7 patients with 14 PNs, while AN localization was performed for 11 patients with 25 PNs. The respective rates of successful localization in these groups were 100% and 96%

Table III. Comparison of VATS related data

Parameter	Hook-wire group	Anchored needle group	<i>P</i> -value
Technical success of limited resection	99.0% (104/105)	100% (107/107)	0.495
Duration of VATS [min]	60.0 (Q1: 40.0; Q3: 106.3)	80.0 (Q1: 60.0; Q3: 115.0)	0.002
Surgical types:			0.581
Wedge resection	68	69	
Segmental resection	10	7	
Wedge/segmental resection + lobectomy	26	31	
Direct lobectomy	1	0	
Blood loss [ml]	10.0 (Q1:5.0; Q3: 20.0)	20.0 (Q1: 10.0; Q3: 50.0)	0.001
Final diagnoses:			0.079
Invasive adenocarcinoma	28	32	
Mini-invasive adenocarcinoma	49	29	
Adenocarcinoma in situ	7	15	
Precancerous lesion	9	11	
Benign	12	10	

VATS - video-assisted thoracoscopic surgery.

Table IV. Subgroup analyses based on multiple PN localization

Parameter	Hook-wire group	Anchored needle group	<i>P</i> -value
Number of patients	7	11	_
Number of PNs	14	25	=
Technical success rate of localization	100% (14/14)	96.0% (24/25)	1.000
Duration of localization [min]	19.0 (Q1: 15.0; Q3: 20.0)	20.0 (Q1: 15.0; Q3: 29.0)	0.649
VAS	4.0 (Q1: 3.0; Q3: 5.0)	3.0 (Q1: 3.0; Q3: 3.0)	0.015
Complications:			
Pneumothorax	42.9% (3/7)	36.4% (4/11)	1.000
Pulmonary hemorrhage	42.9% (3/7)	45.5% (5/11)	1.000
Technical success of limited resection	100% (14/14)	100% (25/25)	=
Duration of VATS [min]	140.0 (Q1: 35.0; Q3: 175.0)	90.0 (Q1: 55.0; Q3: 110.0)	0.586
Surgical types:			0.067
Wedge resection	9	21	
Segmental resection	5	2	
Wedge/segmental resection + lobectomy	0	2	
Blood loss [ml]	20.0 (Q1: 10.0; Q3: 30.0)	20.0 (Q1: 10.0; Q3: 50.0)	0.776

PN – pulmonary nodule, VATS – video-assisted thoracoscopic surgery.

(p=1.000), and these groups exhibited comparable procedural durations for both localization (19.0 min vs. 20.0 min, p=0.649) and VATS (140.0 min vs. 90.0 min, p=0.586) procedures. AN localization was associated with a lower median VAS score as compared to HW localization (3 vs. 4, p=0.015). Comparable pneumothorax (42.9% vs. 36.4%, p=1.000) and pulmonary hemorrhage (42.9% vs. 45.5%, p=1.000) rates were observed in the HW and AN groups (Table IV).

Discussion

Here, the relative clinical efficacy and safety of CT-guided HW and AN approaches to PN localization were compared. While both groups exhibited similar rates of localization success, a significantly lower dislodgement rate was detected in the AN group relative to the HW group, and the only AN case that experienced technical failure was not the result of dislodgement. AN-based localization was also associated with lower levels of pain as compared to the HW-based approach. As such, the use of an AN may represent a more stable and more comfortable alternative to using a HW system for the CT-guided localization of PNs.

Based on these analyses, AN-based approaches to PN localization appear to offer certain advantages over the use of a HW approach. The utilized anchor claw consists of four blunt tips shaped like fish hooks, enabling more reliable fixation than that achieved with the HW system. In addition, this approach uses a soft suture in contrast to the hard steel wire necessary for HW localization, thus improving patient tolerance and placing fewer restrictions on patient activity, as confirmed in several prior studies in which this metal wire was replaced with a suture [13–15].

The present results revealed that the safety profiles and HW- and AN-based localization procedures were comparable. This is in contrast with a previous report wherein pneumothorax rates were similar in the HW and AN groups (31.3% vs. 27.2%, p = 0.397), whereas AN-based localization was associated with a significant reduction in pulmonary hemorrhage incidence (16.9% vs. 37.5%, p = 0.003). No risk factors related to pneumothorax or pulmonary hemorrhage incidence were identified in the present study, and these inconsistent findings may be attributable to the relatively small sample size.

While 6 patients in this study experienced technical failure with respect to their localization procedures, only 1 patient was ultimately unable to undergo VATS-guided limited resection. For those patients who underwent successful localization, resection can be readily performed with the guidance of the localization marker. However, even in some

instances of technical failure, limited resection can still be performed provided the puncture site can be identified intraoperatively [16], although this may prolong the VATS procedural duration. The median VATS duration in the AN group in the present study was significantly longer than that for the HW group (80.0 min vs. 60.0 min, p = 0.002), potentially because the AN group included more patients with multiple PNs as compared to the HW group.

Subgroup analyses were also conducted specifically for those patients who underwent localization procedures for multiple PNs. In these patients, no differences were observed between groups with the exception of pain scores, which were better for patients who underwent HW localization. This may be attributable to the limited sample size for patients with multiple PNs. Preoperative localization procedures for multiple PNs, however, are vital as they can enable the resection of multiple nodules in a one-stage VATS procedure [17, 18].

As an alternative approach, CT-guided coil localization is often performed for patients with PNs [11]. Relative to the HW approach, coil localization strategies are reportedly associated with significantly decreased complication rates [19]. Coil localization procedures, however, are more complex than AN or HW localization given the shape of the coil and the need to deploy its distal end adjacent to the nodule while its proximal end extends outside of the visceral pleura [16]. In some reports, AN localization has been established as a time-saving alternative to coil localization for patients with PNs [16, 20].

There are some limitations to this study. For one, this is a retrospective analysis, and as such it is subject to a high potential for bias. Additional randomized controlled trials will be necessary to validate these findings. In addition, these patients were operated on at two centers, and this may have introduced additional sources of bias owing to variations in the operative experience levels of staff at these institutions. Thirdly, neither of the materials in this study was suitable for localizing the hilar PNs. However, the preoperative localization technique was developed for localizing the peripheral PNs [10]. In the previous studies, whatever the localization materials were, they were only suitable for localizing the peripheral PNs [1, 2, 9]. Lastly, the number of patients with multiple PNs was relatively small, underscoring a need for further confirmation of the results for these patients.

Conclusions

These data highlight AN-based localization as a feasible, well-tolerated, and safe approach to localizing PNs prior to VATS-guided resection, suggesting that this may represent a viable alternative to HW localization.

Acknowledgments

Wen-Jie Zhou, Gang Chen, and Ya-Yong Huang contributed equally to this study.

This study was supported by the Jiangsu Important Subject Development (ZDXK202237).

Conflict of interest

The authors declare no conflict of interest.

References

- Lin J, Wang LF, Wu AL, et al. Preoperative lung nodule localization: comparison of hook-wire and indocyanine green. Videosurgery Miniinv 2023; 18: 149-56.
- Wang SJ, Gao XX, Hui H, et al. Comparison between preoperative hook-wire and liquid material localization for pulmonary nodules: a meta-analysis. Videosurgery Miniinv 2023; 18: 401-9.
- Khodayari Moez E, Warkentin MT, Brhane Y, et al. Circulating proteome for pulmonary nodule malignancy. J Natl Cancer Inst 2023; 115: 1060-70.
- Hoffman RM, Atallah RP, Struble RD, et al. Lung cancer screening with low-dose CT: a meta-analysis. J Gen Intern Med 2020; 35: 3015-25.
- 5. MacMahon H, Naidich DP, Goo JM, et al. Guidelines for management of incidental pulmonary nodules detected on CT images: from the Fleischner Society 2017. Radiology 2017; 284: 228-43.
- Aokage K, Yoshida J, Hishida T, et al. Limited resection for early-stage non-small cell lung cancer as function-preserving radical surgery: a review. Jpn J Clin Oncol 2017; 47: 7-11.
- Kates M, Swanson S, Wisnivesky JP. Survival following lobectomy and limited resection for the treatment of stage I non-small cell lung cancer<=1 cm in size: a review of SEER data. Chest 2011; 139: 491-6.
- 8. Cao J, Yuan P, Wang Y, et al. Survival rates after lobectomy, segmentectomy, and wedge resection for non-small cell lung cancer. Ann Thorac Surg 2018; 105: 1483-91.
- 9. Li CD, Huang ZG, Sun HL, et al. Marking ground glass nodules with pulmonary nodules localization needle prior to video-assisted thoracoscopic surgery. Eur Radiol 2022; 32: 4699-706.
- 10. Wang L, Sun D, Gao M, et al. Computed tomography-guided localization of pulmonary nodules prior to thoracoscopic surgery. Thorac Cancer 2023; 14: 119-26.
- 11. Park CH, Han K, Hur J, et al. Comparative effectiveness and safety of preoperative lung localization for pulmonary nodules: a systematic review and meta-analysis. Chest 2017; 151: 316-28.

- 12. Vuorela AL, Kettunen S, Punto L. Preoperative hook-wire localization of nonpalpable breast lesions by use of standard and stereotactic technique. Anticancer Res 1993; 13: 1873-5.
- 13. Fan L, Yang H, Yu L, et al. Multicenter, prospective, observational study of a novel technique for preoperative pulmonary nodule localization. J Thorac Cardiovasc Surg 2020; 160: 532-9.e2.
- 14. Miyoshi K, Toyooka S, Gobara H, et al. Clinical outcomes of short hook wire and suture marking system in thoracoscopic resection for pulmonary nodules. Eur J Cardiothorac Surg 2009; 36: 378-82.
- 15. Dendo S, Kanazawa S, Ando A, et al. Preoperative localization of small pulmonary lesions with a short hook wire and suture system: experience with 168 procedures. Radiology 2002; 225: 511-8.
- 16. Huang YY, Wang T, Fu YF, et al. Comparison of the effectiveness of anchoring needles and coils in localizing multiple nodules in the lung. BMC Pulm Med 2022; 22: 393.
- 17. Tang X, Jian HM, Guan Y, et al. Computed tomography-guided localization for multiple pulmonary nodules: a meta-analysis. Videosurgery Miniinv 2021; 16: 641-7.
- 18. Wang JL, Ding BZ, Xia FF. Preoperative computed tomography-guided localization for multiple lung nodules: a meta-analysis. Minim Invasive Ther Allied Technol 2022; 31: 1123-30.
- 19. Wang JL, Xia FF, Dong AH, et al. Comparison between coil and hook-wire localization before video-assisted thoracoscopic surgery for lung nodules: a systematic review and meta-analysis. Videosurgery Miniinv 2022; 17: 441-9.
- Huang YY, Liu X, Shi YB, et al. Preoperative computed tomography-guided localization for lung nodules: localization needle versus coil. Minim Invasive Ther Allied Technol 2022; 31: 948-53

Received: 25.11.2023, **accepted:** 18.12.2023. **Online publication:** 30.12.2023.